

FIG. 1

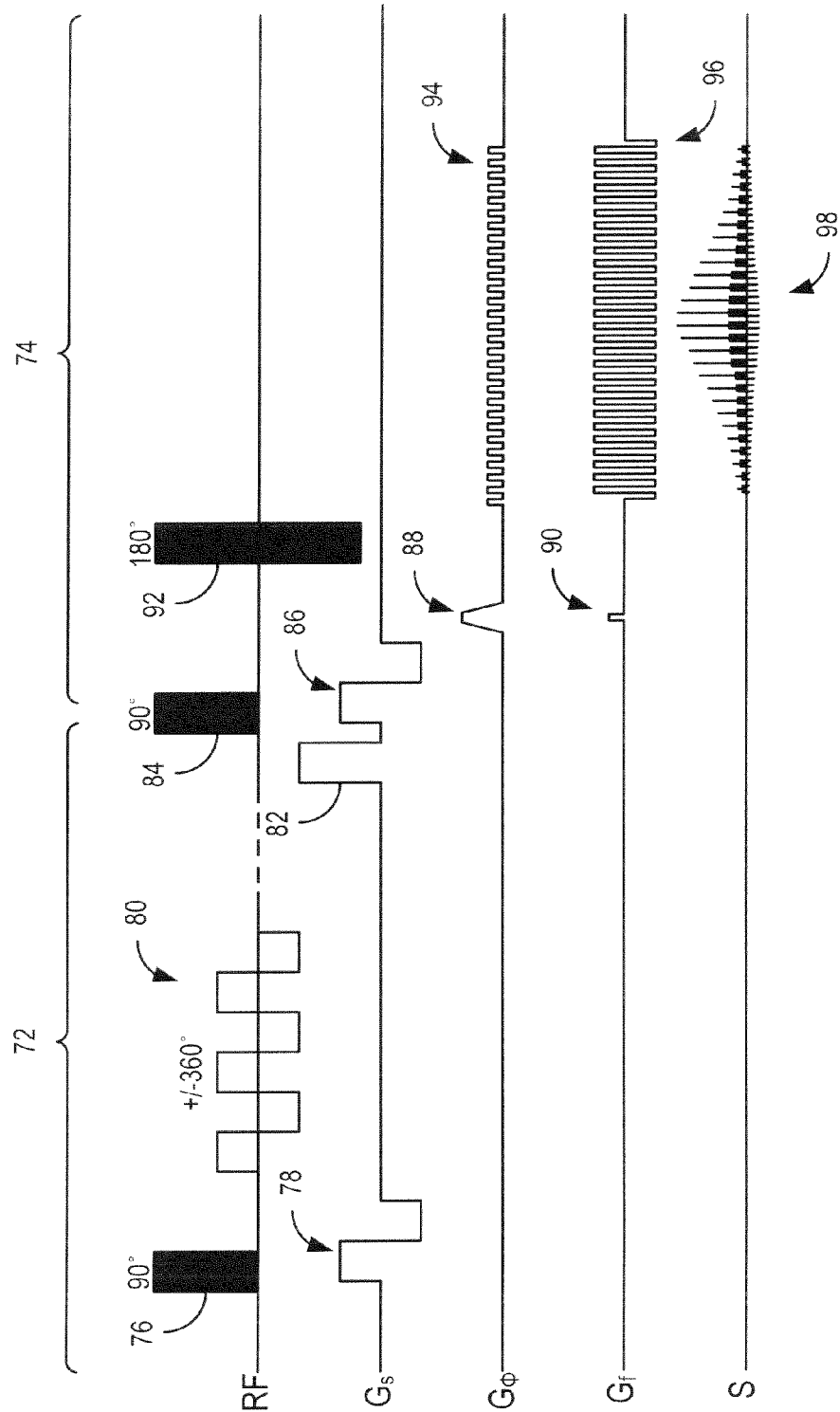

FIG. 2

LOCKED (BACKGROUND) SPINS



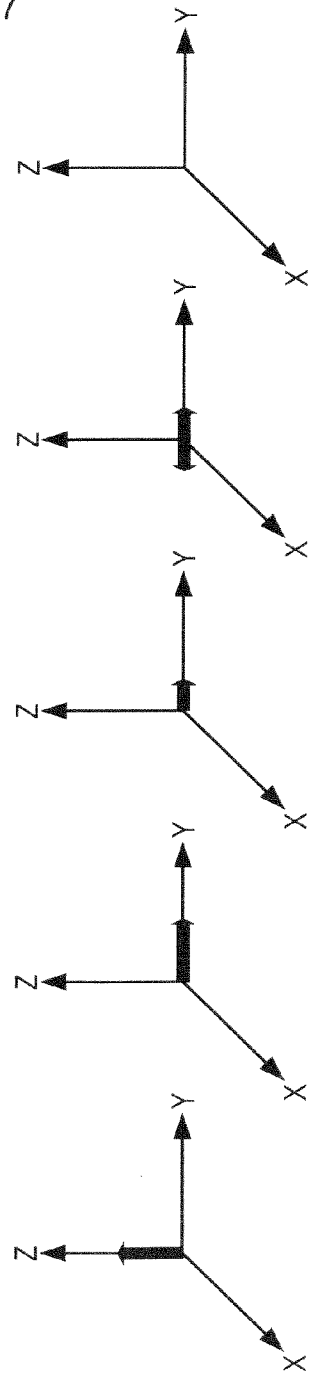

NON-LOCKED (INFLOWING) SPINS



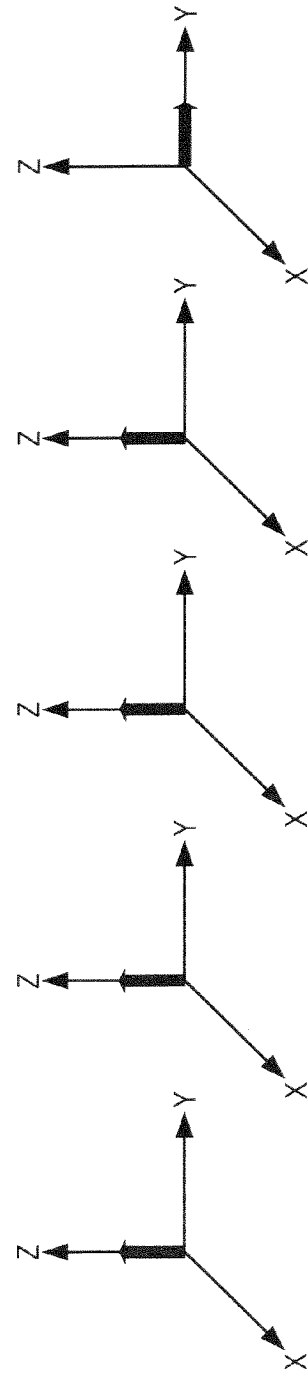

INITIAL      AFTER SLICE SELECTIVE PRE-PULSE      DURING LOCKTIME (TSL)      GRADIENT CRUSHER      AFTER IMAGING RF PULSE

FIG. 3